RESEARCH



Open Access

High frequency of *TERT* promoter mutation in small cell carcinoma of bladder, but not in small cell carcinoma of other origins

Xiaoyong Zheng¹, Jian Zhuge¹, Stephania M Bezerra², Sheila F Faraj², Enrico Munari², John T Fallon III¹, Ximing J Yang³, Pedram Argani², George J Netto² and Minghao Zhong^{1*}

Abstract

TERT promoter mutations were recently discovered in melanoma by next generation sequencing. Subsequently, several malignancies including urothelial carcinoma were also found to be associated with the same TERT promoter mutations. Small cell carcinoma (SCC) of the urinary bladder is a rare subtype with an aggressive clinical course. Despite the frequent occurrence of TERT promoter mutations in urothelial carcinoma, the incidence of the mutations in SCC of the urinary bladder is unknown. In addition, as a potential molecular marker to distinguish SCC of the urinary bladder from SCC of the prostate, lung (SCLC) and other origins, this information may be clinically useful. We collected a total of 11 cases of SCC of the urinary bladder (10 cases are primary SCC of the urinary bladder; 1 case has primary SCC of the urinary bladder and liver metastasis). We also included 20 cases of SCLC, 2 cases of SCC of the prostate, 5 cases of Merkel cell carcinoma, and 6 cases of SCC from other sites (cervical, GE junction, breast, and soft tissue). In addition, 3 cases of non-neoplastic tissue from the matched SCC of bladder patient and 14 cases of benign urinary bladder were also included. All tumor sections have been examined to confirm the diagnosis and to make sure more than 20% are of tumor content. Genomic DNA was isolated from FFPE tissue and a fragment of the TERT promoter (145 bp) was amplified by PCR. The TERT promoter mutations are determined by bi-directional Sanger sequencing. All (11/11) SCC of the urinary bladder bear TERT promoter mutation C228T. Neither of SCC from all other origins nor matched non-neoplastic tissue contains the TERT promoter mutations. We demonstrated a high frequency TERT promoter mutation in SCC of the urinary bladder, but not in SCC of other origin, such as the prostate. The findings further illustrate molecular differences between SCC of the urinary bladder and SCC of other origins, despite their shared morphologic and immunophenotypic similarities. The TERT promoter mutation may be a biomarker differentiating SCC of the urinary bladder from SCC of other origins.

Introduction

Small cell carcinoma (SCC) is a distinct clinicopathologic entity that usually originates from the lung but can also arise in almost any extrapulmonary sites. Extrapulmonary small cell carcinomas (ESCCs) are rare, and have been described most frequently in the urinary bladder, prostate, esophagus, stomach, colon and rectum, gallbladder, larynx, salivary glands, cervix, and skin. Small cell carcinoma of the bladder is a rare, aggressive, poorly differentiated

* Correspondence: zhongm@wcmc.com

¹Department of Pathology, Westchester Medical Center/New York Medical College, 100 Woods road, Valhalla, NY 10595, USA

neuroendocrine neoplasm that is similar to small cell carcinoma of the lung in clinical behavior. In fact, bladder small cell carcinoma is frequently found in conjunction with conventional urothelial carcinoma and/or other histologic variants: squamous and glandular differentiation. Small cell carcinoma of the prostate is also an unusual and aggressive subtype, only accounting for 0.5–2% of all prostate cancers [1]. Approximately 50% of the time, prostatic small cell carcinoma and the two components may be intermingled, thus suggesting a common origin. These phenomena strongly suggest that different SCC may originate from cells of different primary sites. Disregarding



© 2014 Zheng et al.; licensee BioMed Central Ltd. This is an Open Access article distributed under the terms of the Creative Commons Attribution License (http://creativecommons.org/licenses/by/4.0), which permits unrestricted use, distribution, and reproduction in any medium, provided the original work is properly credited. The Creative Commons Public Domain Dedication waiver (http://creativecommons.org/publicdomain/zero/1.0/) applies to the data made available in this article, unless otherwise stated.

Full list of author information is available at the end of the article

the primary origins however, all SCCs have very similar, if not identical, histopathological morphology and immunophenotype. In addition, small cell carcinoma will occasionally be present with metastatic disease. In this scenario, primary site is difficult to define by tumor morphology and IHC stains.

Small cell carcinoma is currently classified as a discrete entity and the same chemotherapy regimens are used in all small cell carcinoma. Exploring the origin of different SCCs may help us understand the carcinogenesis of this aggressive tumor and contribute to a specific target therapy. Acutely, molecular studies have indicated that small cell carcinoma of urinary bladder and usual types of urothelial cancer are derived from the same clonal population. In addition, up to 50% of small cell carcinoma of prostate carries *ERG* translocation, which is commonly seen only in prostate acinar carcinoma [2]. These evidence suggest that at least part of small cell carcinoma of bladder and prostate are not *de novo* and may be derived from usual-types of urothealial carcinoma and prostatic acinar adenocarcinoma, respectively.

Telomerase reverse transcriptase (TERT) activities are frequently upregulated in many human cancers, and are thought to be an important mechanism contributing to human tumorigenesis [3]. Recently, two studies reported [4,5] a high frequency (approximately 70%) somatic mutation in the TERT promoter in melanoma at positions 1,295,228 (C228T) and 1,295,250 (C250T). These mutations create consensus binding motifs for E-twenty six (ETS)/ternary complex factor (TCF) transcription factors (GGA[A/T] or CCGGAA), leading to increased TERT promoter activity. Subsequently, theses mutations have been found to be associated with different types of cancer, including urothelial carcinoma, but not in other common carcinoma, such as: lung, prostate, breast and cervical cancers [6]. However, there is no report about the mutation status in small cell carcinoma of the bladder, prostate, lung or other origins. In this study, we investigated TERT promoter mutations in small cell carcinoma of the bladder, prostate, lung and other primary sites.

Materials and methods

After IRB (WMC, L-10,884 by New York Medical College) approval, the following cases were collected for this study: 20 cases of SCLC (including 3 metastases); 11 cases of SCC of the urinary bladder (including primary SCC of the urinary bladder from 10 patients, one patient with both primary and liver metastasis), 14 cases of normal urinary bladder tissue. 2 cases of prostatic small cell carcinoma; 5 cases of Merkel cell carcinoma; 2 cases of small cell carcinoma from breast; 1 case of small cell carcinoma from breast; 1 case of small cell carcinoma from GE junction and 2 cases of small cell carcinoma from soft tissue. *H&E* sections were reviewed by board-certified pathologists to

confirm the diagnosis and ensure that $\geq 20\%$ of the cells used for DNA purification were neoplastic. Genomic DNA from tissues was isolated by using standard procedures of protease K digestion, QIAGEN kit (QIAamp DNA Mini). A fragment of the TERT promoter was amplified by polymerase chain reaction (PCR) using primers 5'-CAGCGCTGCCTGAAACTC-3' (sense) and 5'-GTCC TGCCCCTTCACCTT-3' (antisense), resulting in a PCR product of 163 bp, which contained the sites of C228T and C250T mutations(chr5: 1,295,228; chr5: 1,295,250, respectively; hg19). Amplification PCR was performed with an initial denaturation at 94°C for 5 min, followed by 40 cycles of 97°C denaturation for 30 sec, 55°C annealing for 30 sec and 68°C elongation for 30 sec. Quality of PCR products was confirmed by gel electrophoresis. Sequencing both strands was performed by using a BigDye terminator v1.1 cycle sequencing kit (Applied Biosystems) on ABI 3500xL genetic analyzer (Applied Biosystems). The statistical analysis was performed by SPSS 16.0 software. Rates of mutation were compared using chi-square test and Fisher's exact tests among groups. A P value less than 0.05 was considered as statistically significant.

Results

Among all 11 cases of SCC of the urinary bladder evaluated for TERT promoter mutation, 2 were radical cystectomy, 2 were transurethral resections of bladder tumor (TURBT), 5 were bladder tumor biopsy and 1 was with both partial cystectomies and metastatic biopsy from liver. The average patient age was 75 years (range: 53-88), with 6 males and 4 females. Almost all primary cases showed additional non-SCC components including: usual urothelial carcinoma, carcinoma with squamous or glandular differentiation. After PCR and sequencing, TERT C228T mutation was identified in all 11 cases (100%) of bladder SCC (Figure 1). The non-neoplastic tissue from 3 cases with separate normal tissue blocks did not show TERT promoter mutation (0/3). All cases with benign urinary bladder tissue have no *TERT* promoter mutation (0/14). This confirmed that TERT promoter mutation is a high frequency genetic alteration in SCC of bladder and it is somatic. None of SCC of the urinary bladder is GATA-3 positive by immunohistochemistry staining.

In 20 SCLC cases, 3 (15%) were wedge resections, 14 (70%) were lung biopsies, 2 (10%) were metastases liver biopsy, and 1 (5%) was metastasis in adrenal gland. The average patient age was 68 years (range: 56–82), with 9 males and 11 females. None of these cases of SCLC (0/20), including metastases of liver or adrenal, showed no *TERT* promoter mutation.

In 2 prostate small cell carcinomas, one was from prostatic needle biopsy which showed 3 of 12 cores contained SCC; the other one was from a bladder neck lesion biopsy from a patient who had a prostatomy

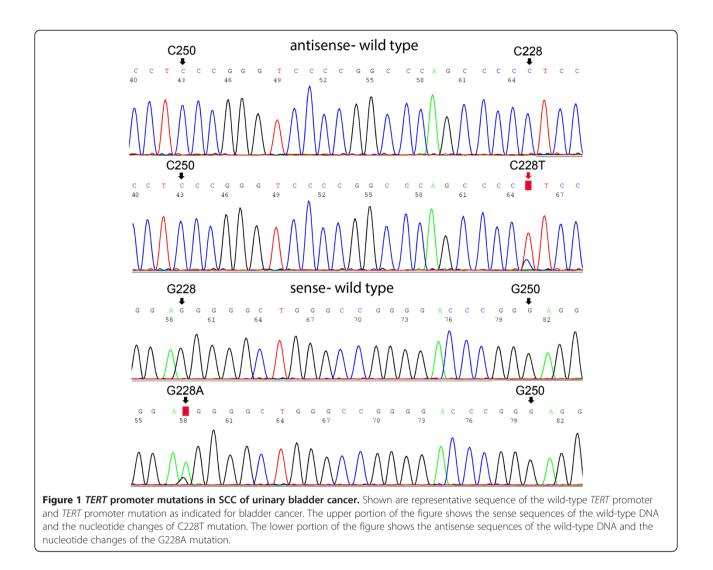

10 years ago due to cancer. *TERT* promoter mutation was identified in neither case.

In small cell carcinoma from other origins, including 5 cases of Merkel cell carcinoma, 2 case from cervix; 1 case from breast; 1 case from GE junction and 2 cases from soft tissue in extremities, no *TERT* promoter mutation was identified in all of these cases (Table 1).

Discussion

Small cell carcinoma (SCC) most commonly arises in the lower respiratory tract of chronic smokers and is usually rapidly evolving and lethal. It is rare for SCC to arise in extra pulmonary sites which including urinary bladder and prostate. Histologic criteria for the diagnosis of extrapulmonary SCC are the same as those for pulmonary SCC. The tumor usually has a patternless type of diffuse growth, whereas occasionally and focally, nests and trabeculae are observed. The tumor cells have sparse cytoplasm and consequently exhibit nuclear crowding and molding. Nucleoli are often inconspicuous, and the chromatin is finely stippled (salt-and-pepper). Frequent mitoses, crush artifact, geographic necrosis, and Azzopardi effect are seen. In addition to morphological similarity, no immunohistohistochemical (IHC) marker(s) can reliably differentiate SCC among lung, prostate, bladder or other

Table 1 TERT promoter mutation in SCC of different
origins (Chi-Square Tests <i>P</i> < 0.05)

Location	TERT promoter mutation
SCC of Lung	0% (0/20)
SCC of Bladder	100% (11/11)
Counterpart normal tissue of above case	0% (0/3)
Benign urinary bladder tissue	0% (0/14)
SCC of Prostate	0% (0/2)
Merkel cell carcinoma	0% (0/5)
Other origins (breast, extremities, JE junction, Cervix, etc.)	0% (0/6)

origins. A case series [7] in 2001 found TTF-1 positivity in 42% (21 of 50) of extrapulmonary SCC cases, including prostate and urinary bladder (1/3 each) primaries. A series 44 cases of SCC of the urinary bladder cases study also showed: TTF-1+, 11 (25%); synaptophysin+, 22 (50%) [8]. TTF-1 is often positive in prostate small cell carcinomas [9,10]. Prostate-specific immunostains (such as PSA, p501s and PSMA) are positive in only a minority of small cell carcinoma (approximately 20–25%) [10,11] AR and NKX3-1 were not expressed in the majority of small cell carcinoma, although the majority of the concurrent acinar foci were positive for these markers [2]. Therefore, it is almost impossible for pathologists to determine the origin by SCC by morphology and IHC stains.

Despite their shared histologic morphologies and IHC profiles, some evidence suggest that SCC is not de novo and arise from usual type of carcinoma at different primary sites. First of all, SCCs are more frequently admixed with other histologic subtype(s). In fact, almost all SCC of bladder cases in our study demonstrated additional non-SCC components: frequently high grade urothelial carcinoma, as well as squamous and/or glandular differentiation. All SCC of lung cases in this study did not show additional usual carcinoma, perhapsdue to small tissue of biopsy. One of two prostatic SCCs had previous prostatic acinar adenocarcinoma, Gleason score 4+3. Additionally, molecular genetic studies have also suggested a common clonal origin for bladder SCC and coexisting bladder UC [12,13]. X chromosomal inactivation analysis [12] in females illustrated the same nonrandom inactivation in both SCC of the urinary bladder and usual UC. Identical point mutations of TP53 were found in invasive SCC of the urinary bladder and coexisting UC in situ; further more, no loss of heterozygosity of 9 microsatellite markers and TP53alu was found in either component [13]. In prostatic SCC, it has been found that ERG rearrangements in nearly half of SCC of the prostate is a similar rate of the same rearrangements in prostatic acinar carcinomas; and these rearrangements have not been detected in SCC of the urinary bladder or lung [2]. It has been well established that Merkel cell virus is strongly associated with only Merkel cell carcinoma, but not SCC of any other origins. Recent reports [14,15] also revealed that small cell carcinoma of the ovary, hypercalcemic type, displays frequent inactivating germline and somatic mutations in SMARCA4, and this mutation is very rare in other common tumors. All of these evidence strongly suggest that despite large overlapping of morphology and immunophenotype, SCC from different origins may not have the same oncogenesis at molecular level. Different type of SCC may need specific treatment and management.

TERT promoter mutations, originally be discovered in ~70% melanoma, have also been found to be the most common

genetic mutations of UC. Interestingly, these mutations have very low incidence in other prevalent carcinomas: lung, prostate and colon cancers. This phenomenon promotes us to evaluate TERT promoter mutations in SCC of different origins. Our data showed that no TERT promoter mutations were identified in SCC of lung, prostate and other origins, in contrast, all SCC of bladder harbor TERT promoter mutation: C228T. These incidences of TERT promoter mutations in SCC of different origins are concord with those counterpart usual carcinomas. Multiple studies [16-18] including our unpublished results demonstrated that up to 70-80% UC carries the TERT promoter mutations disregarding grade, stage or location. This study showed 100% SCC of bladder carry TERT promoter mutation: C228T. Additionally, no C250T TERT promoter mutation, the second most common mutation in UC, is identifies in SCC of bladder. The difference may partly due to relative small number cases (10) of SCC bladder, but the difference is statically significance. To confirm and understand the biological meaning of this difference, larger case number studies are required.

Interestingly, the tumors from both primary and liver metastasis of SCC bladder demonstrated the same mutation. This further supports that *TERT* promoter mutations can be used as a SCC bladder marker to determine the primary site of metastatic SCC. Since low frequency to none of TERT promoter mutations are in SCC of lung, prostate and other sites, only positive mutation could be suggestive of bladder origin. The negative mutations could be unfavored bladder origin, but could not be used to distinguish among other origins. The studies of using TERT IHC stain as a surrogate test for TERT promoter mutations are few and results are controversial. TERT expression upregulation is very common in many tumors and probably is caused by different molecular mechanisms. These mutations create consensus binding motifs for E-twenty six (ETS)/ternary complex factor (TCF) transcription factors (GGA[A/T] or CCGGAA) leading to increased TERT promoter activity and subsequently TERT transcriptional upregulation. Presumably, TERT IHC stain can detect TERT expression upregulation. However, TERT expression upregulation could not be distinguished between TERT promoter mutations and other molecular mechanisms, such as gene amplification. TERT promoter mutations in urothelial bladder cancer are not associated with TERT mRNA levels [17]. Thus, molecular method is still the only reliable approach to detect TERT promoter mutations.

In summary, we reported high frequency *TERT* promoter mutation in SCC of bladder, but not in SCC of other origins. This further illustrated the heterogeneity of SCC at molecular level and provided an addition piece of evidence that origination of SCC bladder may be as the same as that of usual urothelial carcinoma. Most

importantly, *TERT* promoter mutation can be used as a potential biomarker for bladder small cell carcinoma.

Competing interests

The authors declare that they have no competing interests.

Authors' contribution

XZ, JF and MZ designed study; XZ, JZ and MZ performed study; SB, SF, EM XY, PA and GN contributed important reagent and material; XZ and MZ wrote manuscript. All authors read and approved the final manuscript.

Acknowledgement

This study is supported by Pathology resident research fund from Westchester Medical Center/New York Medical College.

Author details

¹Department of Pathology, Westchester Medical Center/New York Medical College, 100 Woods road, Valhalla, NY 10595, USA. ²Department of Pathology, Johns Hopkins Hospital, Pathology, Baltimore, MD, USA. ³Department of Pathology, Northwestern University, Pathology, Chicago IL, USA.

Received: 25 May 2014 Accepted: 29 June 2014 Published: 20 July 2014

References

- Palmgren JS, Karavadia SS, Wakefield MR: Unusual and underappreciated: small cell carcinoma of the prostate. Semin Oncol 2007, 34:22–29.
- Lotan TL, Gupta NS, Wang W, Toubaji A, Haffner MC, Chaux A, Hicks JL, Meeker AK, Bieberich CJ, De Marzo AM, Epstein JI, Netto GJ: ERG gene rearrangements are common in prostatic small cell carcinomas. *Mod Pathol* 2011, 24:820–828.
- Smekalova EM, Shubernetskaya OS, Zvereva MI, Gromenko EV, Rubtsova MP, Dontsova OA: Telomerase RNA biosynthesis and processing. *Biochemistry* (*Mosc*) 2012, 77:1120–1128.
- Horn S, Figl A, Rachakonda PS, Fischer C, Sucker A, Gast A, Kadel S, Moll I, Nagore E, Hemminki K, Schadendorf D, Kumar R: TERT promoter mutations in familial and sporadic melanoma. *Science* 2013, 339:959–961.
- Huang FW, Hodis E, Xu MJ, Kryukov GV, Chin L, Garraway LA: Highly recurrent TERT promoter mutations in human melanoma. *Science* 2013, 339:957–959.
- Killela PJ, Reitman ZJ, Jiao Y, Bettegowda C, Agrawal N, Diaz LA Jr, Friedman AH, Friedman H, Gallia GL, Giovanella BC, Grollman AP, He TC, He Y, Hruban RH, Jallo GI, Mandahl N, Meeker AK, Mertens F, Netto GJ, Rasheed BA, Riggins GJ, Rosenquist TA, Schiffman M, Shih IM, Theodorescu D, Torbenson MS, Velculescu VE, Wang TL, Wentzensen N, Wood LD, *et al*: TERT promoter mutations occur frequently in gliomas and a subset of tumors derived from cells with low rates of self-renewal. *Proc Natl Acad Sci U S A* 2013, 110:6021–6026.
- Cheuk W, Kwan MY, Suster S, Chan JK: Immunostaining for thyroid transcription factor 1 and cytokeratin 20 aids the distinction of small cell carcinoma from Merkel cell carcinoma, but not pulmonary from extrapulmonary small cell carcinomas. Arch Pathol Lab Med 2001, 125:228–231.
- Alijo Serrano F, Sanchez-Mora N, Angel Arranz J, Hernandez C, Alvarez-Fernandez E: Large cell and small cell neuroendocrine bladder carcinoma: immunohistochemical and outcome study in a single institution. *Am J Clin Pathol* 2007, **128**:733–739.
- 9. Jonathan I: Epstein GJN: Biopsy Interpretation of the Prostate. Fourth Edition edn. Philadelphia: Lippincott, Williams & Wilkins; 2008.
- Wang W, Epstein JI: Small cell carcinoma of the prostate. A morphologic and immunohistochemical study of 95 cases. Am J Surg Pathol 2008, 32:65–71.
- Yao JL, Madeb R, Bourne P, Lei J, Yang X, Tickoo S, Liu Z, Tan D, Cheng L, Hatem F, Huang J: Anthony di Sant'Agnese P: Small cell carcinoma of the prostate: an immunohistochemical study. *Am J Surg Pathol* 2006, 30:705–712.
- Cheng L, Jones TD, McCarthy RP, Eble JN, Wang M, MacLennan GT, Lopez-Beltran A, Yang XJ, Koch MO, Zhang S, Pan CX, Baldridge LA: Molecular genetic evidence for a common clonal origin of urinary

bladder small cell carcinoma and coexisting urothelial carcinoma. *Am J Pathol* 2005, **166**:1533–1539.

- Gaisa NT, Tilki D, Losen I, Dahl E, Stoehr R, Stief CG, Knuchel R: Insights from a whole cystectomy specimen–association of primary small cell carcinoma of the bladder with transitional cell carcinoma in situ. *Hum Pathol* 2008, 39:1258–1262.
- Ramos P, Karnezis AN, Craig DW, Sekulic A, Russell ML, Hendricks WP, Corneveaux JJ, Barrett MT, Shumansky K, Yang Y, Shah SP, Prentice LM, Marra MA, Kiefer J, Zismann VL, McEachron TA, Salhia B, Prat J, D'Angelo E, Clarke BA, Pressey JG, Farley JH, Anthony SP, Roden RB, Cunliffe HE, Huntsman DG, Trent JM: Small cell carcinoma of the ovary, hypercalcemic type, displays frequent inactivating germline and somatic mutations in SMARCA4. Nat Genet 2014, 46:427–429.
- Jelinic P, Mueller JJ, Olvera N, Dao F, Scott SN, Shah R, Gao J, Schultz N, Gonen M, Soslow RA, Berger MF, Levine DA: Recurrent SMARCA4 mutations in small cell carcinoma of the ovary. *Nat Genet* 2014, 46:424–426.
- Liu X, Wu G, Shan Y, Hartmann C, von Deimling A, Xing M: Highly prevalent TERT promoter mutations in bladder cancer and glioblastoma. *Cell Cycle* 2013, 12:1637–1638.
- Allory Y, Beukers W, Sagrera A, Flandez M, Marques M, Marquez M, van der Keur KA, Dyrskjot L, Lurkin I, Vermeij M, Carrato A, Lloreta J, Lorente JA: Carrillo-de Santa Pau E, Masius RG, Kogevinas M, Steyerberg EW, van Tilborg AA, Abas C, Orntoft TF, Zuiverloon TC, Malats N, Zwarthoff EC, Real FX: Telomerase reverse transcriptase promoter mutations in bladder cancer: high frequency across stages, detection in urine, and lack of association with outcome. *Eur Urol* 2014, 65:360–366.
- Kinde I, Munari E, Faraj SF, Hruban RH, Schoenberg M, Bivalacqua T, Allaf M, Springer S, Wang Y, Diaz LA Jr, Kinzler KW, Vogelstein B, Papadopoulos N, Netto GJ: TERT promoter mutations occur early in urothelial neoplasia and are biomarkers of early disease and disease recurrence in urine. *Cancer Res* 2013, 73:7162–7167.

doi:10.1186/s13045-014-0047-7

Cite this article as: Zheng *et al.*: **High frequency of** *TERT* **promoter mutation in small cell carcinoma of bladder, but not in small cell carcinoma of other origins.** *Journal of Hematology & Oncology* 2014 **7**:47.

Submit your next manuscript to BioMed Central and take full advantage of:

- Convenient online submission
- Thorough peer review
- No space constraints or color figure charges
- Immediate publication on acceptance
- Inclusion in PubMed, CAS, Scopus and Google Scholar
- Research which is freely available for redistribution

) **BioMed** Central

Submit your manuscript at www.biomedcentral.com/submit